

Fluid and Membrane treatment Five-year-old non-healing venous leg ulcer



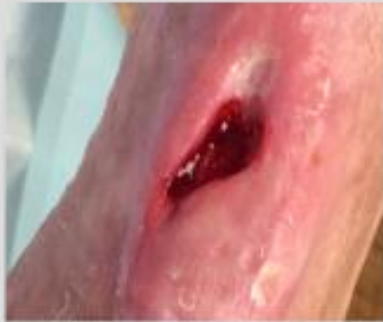

Pre- treatment 3/14/18



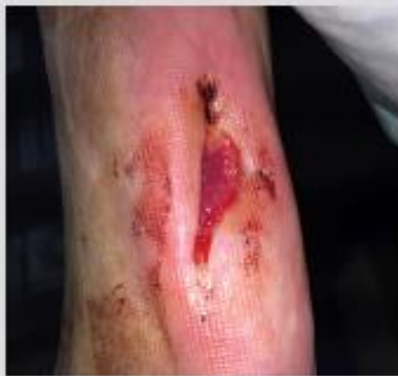

Post treatment 3/16/18

61 year-old male patient

Insulin-dependent diabetic x30 years;
peripheral vascular disease

Wound measurements: approximately
2.0cm x 4.0cm. Depth: 1.5cm

Observation: mild to moderate exudate / no odor

Hardened Keloid scarring to surrounding wound



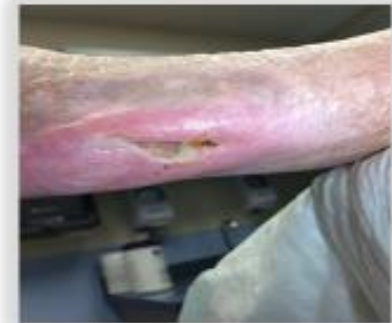

Post treatment 3/23/18



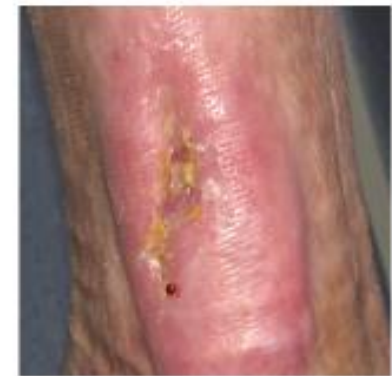

Post treatment 3/30/18

BIOLAB
SCIENCES

Proprietary and Confidential © 2019 BioLab Sciences